ISSN: 2277-8713 IJPRBS

ISSN: 2277-8713



INTERNATIONAL JOURNAL OF PHARMACEUTICAL RESEARCH AND BIO-SCIENCE

# EVALUATION OF HEPATOPROTECTIVE ACTIVITY OF AQUEOUS EXTRACT OF ALOE VERA



Dr. RAVI KANT<sup>1</sup>, Dr. PARUL RAO<sup>2</sup>, Dr. VIPIN KUMAR<sup>3</sup>, Dr. K.K. SAXENA<sup>4</sup>



#### **IJPRBS-QR CODE**

PAPER-QR CODE

- 1. Assistant Professor, Department of Pharmacology, S.N. Medical College Agra.
- 2. Junior Resident, Department of Pathology, S.N. Medical College Agra.
- 3. Assistant Professor, Department of Pharmacology, S.N. Medical College Agra.
- 4. Professor, Department of Pharmacology, L.L.R.M. Medical College Meerut.

**Accepted Date:** 

# Abstract

31/12/2012 The Aim of this study was to investigate the hepatoprotective effect of aqueous extract of Aloe vera against carbontetrachloride induced hepatotoxicity in rats. 36 **Publish Date:** Albino wistar rats (150-200g) were taken & divided into six groups. I group was giver 27/02/2013 normal saline (2ml/100g orally), II group received 1 ml/kg of carbontetrachloride intraperitoneally (i.p.), III group was given Liv.52 (2 ml/kg) orally for ten days followec **Keywords** by carbontetrachloride i.p. on 10<sup>th</sup> day. IV, V & VI groups received Aloe vera extract Hepatotoxicity, (2ml/100g/day) for 10, 20 & 30 days respectively followed by carbontetrachloride i.p Carbon tetrachloride, on 10<sup>th</sup>, 20<sup>th</sup> & 30<sup>th</sup> days. Animals of all the groups were fasted for 24 hours. Then, the rats were anaesthetized with ketamine (75 mg/kg) and diazepam (10 mg/kg). Blooc Aloe Vera, was collected & then animals were sacrificed to take out the liver for histopatholgica Antioxidants, examination. The sera were used to estimate alanine aminotransferase, alkaline phosphatase & total billirubin and liver were subjected to histopathologica Free radical scavenger. examination. Alkaline phosphatase, alanine transaminase & total billirubin level ir normal saline treated group were in normal range, while these were significantly increased in carbon tetra chloride treated group. Aloe vera extract displayec **Corresponding Author** significantly low values of alkaline phosphatase, alanine aminotransferase & billirubir in group III, IV & V. This hepatoprotection by Aloe vera was also reflected in histology Dr. Ravi Kant It can be concluded that Aloe vera extract is a potent hepatoprotective agent.

#### INTRODUCTION:

Liver is the largest organs in human body. It is the chief site for intense metabolism and excretion. So it is continuously and variedly exposed to environmental toxins, and abused by poor drug habits and alcohol, which can eventually lead to various liver disorders.

Till date available modern drugs have not been able to come up with a satisfactory answer for liver disorders<sup>1,2</sup> (Karan et al., 1999; Chaterriee et al., 2000). In the absence of reliable liver protective drugs in allopathic system of medicine, herbs are claimed to have important role in the management of various liver disorders. Liv.52 is such a kind of herbal formulation of The Himalaya Drug Company India. It is a mixture of extracts of 7 herbs viz Capparis spinosa, Cichorium intybus, Solanum niqrum, Terminalia arjuna, Cassia occidentalis, Achillea millefolium, Tamarix gallica and used for the treatment of various liver diseases. It has more than 250 research articles published in its favor including experimental as well as clinical studies in various national and international journals.<sup>3</sup>

(http://www.himalayahealthcare.com/rese archpaper/liv52.htm). That is why; Liv.52 was used as standard in the present study.

Aloe vera is a plant which belongs to ashphodelacae family and has been shown to be hepatoprotective by the Ayurvedic system of medicine in India and North America<sup>4</sup>

(http://www.karinya.com/liver.htm) as well as its uses in other diseases like in heart burn, irritable bowel syndrome, ulcerative colitis, diabetes mellitus, hyperlipidaemia and as an immunostimulant.

However, the Literature reviews indicate that the hepatoprotective activity of Aloe vera has not been scientifically evaluated so far. Therefore, the present study is intended to evaluate hepatoprotective activity of aqueous extract of Aloe vera in experimentally induced hepatotoxicity in albino rats.

#### MATERIALS AND METHODS

Preparation of plant extract

The Aloe vera plant was collected from the local market of Meerut, UP (India) in August 2009. The plant was authenticated by the

### ISSN: 2277-8713 IJPRBS

Botany Department of CCS University, Meerut, UP (India). The leaves were washed with clean water, cut into pieces and weighed. 250g of the cut leaves were pulverized in an electric blender (Philip Electrical, UK), soaked in 2 litres of water for 3 hours and later filtered through a 1mm mesh sieve. The filtrate was made up to 10 litres with water, making a working dilution of 25,000ppm of the water extract of Aloe vera.

#### Study design

Albino Wistar rats of either sex (weighing 150-200g) were obtained from authorized animal house (Jamia Hamdard, Delhi, India). The animals were housed in cages under controlled conditions of temperature (25°C) and alternating 12 hour cycle of light and darkness. The animals had free access to standard rat pellet diet (Lipton India Ltd.) and tap water ad lib. After one week of acclimatization, the animals were considered suitable for study. These animals were divided into six groups of six animals each.

Group-I was given normal saline 2ml/100g per orally in addition to the standard rat pellet diet and tap water.

Group-II was given 1 ml/kg of a 50% v/v solution of  $CCL_4$  (Nice Chemicals Pvt. Ltd., Cochin) in olive oil intraperitoneally.

Group-III was given Liv.52 syrup (2 ml/kg) orally for 10 days followed by CCL<sub>4</sub> intraperitoneally as in Group-II. The Liv.52 was administered by gavage method with animals fasted 3-4 hours prior and 1 hour after administration to ensure proper absorption. CCL<sub>4</sub> dose was given concomitantly with the last (10<sup>th</sup> day) dose of Liv.52.

Group-IV received the test compound in the dose of 2ml/100g/day twice daily orally for the duration of 10 days followed by CCL<sub>4</sub> intraperitoneally as in Group-II.

Group-V was given the test compound as in group IV for the duration of 20 days followed by  $CCL_4$  intraperitoneally on  $20^{th}$  day.

Groups-VI received the test compound as in group V for 30 days followed by CCL<sub>4</sub> intraperitoneally on 30<sup>th</sup> day. Every time the test compound was administered by gavage method with animals fasted 3-4 hours prior and 1 hour after administration to ensure proper absorption. Food was completely restricted after the administration of CCL<sub>4</sub> in

Groups II-VI. Animals of all the groups were fasted for 24 hours (during which duration water remained freely available) after which they were given anaesthesia, Ketamine (75 mg/kg) and Diazepam (10 mg/kg) intraperitoneally<sup>5</sup> (Wixson et al., 1987). Blood was collected from the anaesthetized animals from retro-orbital plexus. After blood collection the animals were sacrificed to take out the liver for histopatholgical examination.

# **Biological study parameters**

The collected blood, after a standing time of half an hour, was centrifuged in Remi R-8 centrifuge at 2500 rpm for 10 min. The serum so obtained was used to estimate the intended biochemical study parameters viz. Alanine transaminase (ALT) based on 2, 4-dinitrophenylhydrazine method<sup>6</sup> (Reitman et al., 1957), Alkaline phosphatase (ALP) based on Kind and King's method<sup>7</sup> (Kind et al., 1954) and Total bilirubin based on modified Jendrassik and Grof's method<sup>8</sup> (Tietz et al., 1986).

Statistical significance was determined using Student- t Test. The difference in results between groups was considered as significant if P<0.05. The results are expressed as mean±SEM of six animals from each group<sup>9</sup> (Ghosh 2008).

# Histopathology

The liver was excised from the animals and washed with the normal saline. About one cm piece was cut and fixed in 10% neutral formalin for 12-24 hours. It was then dehydrated and cleared with ethanol and xylene respectively followed by embedding in paraffin wax from which blocks were prepared. Sections of 5µm thickness were prepared from the blocks using a microtome<sup>10</sup> (Talib et al., 2007). These were processed in alcohol-xylene series and were stained with Harris haematoxylin and eosin stain<sup>11</sup> (Clayden et al., 1971) and subjected to histopathological examination.

# RESULTS

ALT level in normal saline treated group was 35.41 $\pm$ 7.05 IU/l. It was found to be significantly increased (p<0.01) with administration of CCl<sub>4</sub> to 444.38 $\pm$ 48.69 IU/l. Pretreatment with known hepatoprotective preparation Liv.52 significantly (p<0.01) limited the rise in ALT levels after CCl<sub>4</sub> administration to 114.43 $\pm$ 21.99 IU/l. Administration of aqueous extract of Aloe vera exhibited dose dependant limitation of

ALT rise after CCl<sub>4</sub> administration. Although the doses of 2 ml/100g for 10 days and 2 ml/100g for 20 days showed a significant limitation (p<0.01) of ALT rise (298.48±27.56 IU/I and 194.92±13.38 IU/I respectively) when compared to CCl<sub>4</sub> treated group, it did not match the efficacy of Liv.52 treated group. However, in dose of 2 ml/100g for 30 days, the Aloe vera extract showed much more efficacy, in limiting the ALT rise, to 117.63±12.67 IU/I, which was highly significant (p<0.01) (Table.1, Fig.1)

A highly significant (p<0.01) rise in serum ALP levels was seen in  $CCl_4$  treated group (554.22±64.92 IU/I) as compared to the normal saline treated group (76.74±10.76 IU/I). The rise in serum ALP was significantly low (p<0.01) in Liv.52 treated group (212.09±20.42 IU/I) as compared to only  $CCl_4$  treated group.

The effect of Aloe vera treatment on serum ALP levels was dose related and followed similar trends to those of ALT. As with ALT, the doses of 2ml/100g for 10 days and for 20 days produced significantly less (p<0.01) increments in serum ALP (394.76±17.93 and 290.22±20.06 IU/I respectively) as compared to the CCl<sub>4</sub> treated group. However, in dose of 2ml/100g for 30 days, Aloe vera showed significantly better (p<0.01) prevention in rise of ALP (195.34±17.87) (Table.1, Fig.2)

CCl<sub>4</sub> significantly increased (p<0.01) the serum bilirubin (2.77±0.55 mg/dl) as compared to normal saline treated group (0.29±0.17 mg/dl). Although each of the treated groups with either Liv.52 or Aloe vera displayed significantly low values of total bilirubin (p<0.01 for all) as compared to CCl<sub>4</sub> treated group, they failed to show significant difference anv among themselves. The total bilirubin levels for Liv.52, Aloe vera 2 ml/100g for 10, 20, and 30 days were 0.31±0.17, 0.63±0.16, 0.45±0.16, and 0.27±0.05 mg/dl respectively. It is worth noting that the total bilirubin values for the treatment received groups (Aloe vera and Liv.52) were in the normal range (Normal range for total bilirubin in albino rats: 0-0.55 mg/dl. (Table.1, Fig.3)

#### Effect on histology

Histology of liver of normal saline treated group showed normal architecture. The hepatic cords and the sinusoids were well visible (Fig.4). Classical centrizonal necrosis

was seen in the CCl<sub>4</sub> treated group. The hepatocytes around the central vein were necrosed with no distinguishable nuclei (Fig.5). Liv.52 treated group revealed very mild signs of liver injury. Only difference from the normal saline treated group was the presence of inflammatory cells and constricted sinusoids indicating apparent hepatocyte swelling (Fig.6). The group treated with Aloe vera (2 ml/100g for 10 days) showed feathery degeneration in the centrizonal area which was the predominant histological feature of this group. Necrosis was absent (Fig.7). The predominant feature of the group treated with Aloe vera for 20 days was the presence of fatty changes in the centrizonal area. Necrosis was not seen (Fig.8). Almost normal hepatic lobule architecture was seen in the group treated with Aloe vera for 30 days, the only difference being the presence of constricted sinusoids, pointing towards mild hepatocyte swelling. No necrosis or inflammation was seen. (Fig.9)

#### DISCUSSION

Liver damage induced by  $CCl_4$  is a commonly used model for the screening of hepatoprotective drugs<sup>12</sup> (Slater, 1965). It is

### ISSN: 2277-8713 IJPRBS

metabolically activated by the cytochrome P-450 dependent mixed oxidease in the endoplasmic reticulum to form trichloromethyl free radical (CCl<sub>3</sub>) which combined with cellular lipids and proteins in the presence of oxygen to induce lipid peroxidation<sup>13,14,15</sup> (Recknagel et al., 1976; Recknagel et al., 1983; DeGroot et al., 1986). These result in changes in structures of the endoplasmic reticulum and membranes of other orgenalles, loss of metabolic enzyme activation, reduction of protein synthesis and loss of glucose 6 phosphatase activation, leading to liver injury and elevated levels of transaminases, alkaline phosphatase, bilirubin etc.<sup>16,17,18,19</sup> (Recknagel et al., 1973; Gravel et al., 1979; Wolf et al., 1980; Azri et al., 1992).

Serum alanine transaminase, and alkaline phophatase were found to be significantly elevated after CCl<sub>4</sub> administration (Table 1, Fig. 1 & 2) though the rise in bilirubin level was not to the same extent like ALP and ALT.<sup>20,21</sup> (Visweswaram et al., 1994; Jayasekhar et al., 1997) This could be explained by the fact that bilirubin reaches at peak serum level in the second hour after CCl<sub>4</sub> administration and probably declines afterwards.<sup>22</sup> (Kulcsar et al., 1997) Blood

collection in the present study was 24 hours after CCl<sub>4</sub> administration and thus, the

serum bilirubin levels would have been on the decline (Table 1, Fig. 3). Further, histopathology showed severe centrizonal necrosis, hepatocyte necrosis, portal inflammatory inflammation, cells infiltration, and macro and micro- vesicular steatosis (Fig. 5). The preferential affection of zone 3 is attributed to the enzyme specificity and metabolic heterogenecity of hepatocytes as suggested by Gumucio<sup>23</sup> (Gumucio 1989).

It was observed, that Liv.52 significantly suppressed the rise of ALT and ALP after CCl<sub>4</sub> challenge. It also normalized the bilirubin levels (Table 1, Fig. 1, 2, & 3). This biochemical protection was also reflected in the histology which showed only mild hepatocellular swelling with the presence of some inflammatory cells (Fig. 6).

Aloe vera exhibited dose dependant hepatoprotection, both biochemically and histologically (Table 1, Fig. 1, 2, 3, 7, 8 & 9). It is interesting to note that the Aloe vera extract (2ml/100g) for 30 days provided better results with ALP as compared to Liv.52. Same dose for same duration gave

ISSN: 2277-8713 **IJPRBS** 

good protection from increasing ALT though level of protection was slightly less as compared to Liv.52. In all Aloe vera treated groups and Liv.52 treated group, the bilirubin levels were in normal range.<sup>22</sup> (Kulscar et al., 1997)

Since formation of free radicals by cytochrome P450 after metabolism of CCl<sub>4</sub><sup>24</sup> (Weber et al., 2003) has been implicated for lipid peroxidation mediated hepatocyte injury, the hepatoprotective mechanisms of Liv.52 has been ascribed to inhibitory effect on the microsomal enzymes so that generation of free radicals is limited. Liv.52 is also claimed to act as free radical thereby scavengers preventing lipid peroxidation. Another suggested mechanism of Liv.52 is its anti-oxidant property, on account of which it may exert an inhibitory effect on lipid peroxidation and stimulatory effect on hepatic regeneration as well.<sup>25,26,27</sup> (Wroblewski et al., 1955; Molander et al., 1957; Zelman et al., 1959)

Aloe vera leaves contain a range of biologically active compounds, the best studied being acetylated mannans, polymannans, anthraquinone C-glycosides,

anthrones and <u>anthraquinones</u> and various <u>lectins</u><sup>28,29,30</sup> (Boudreau et al., 2006; King et al., 1995; Eshun et al., 2004). The possible hepatoprotective mechanism of aqueous extract of Aloe vera is not clearly known. It is assumed that the effect of Aloe vera extract on liver protection may be due to several reasons. It may be related to glutathione-mediated detoxification. Aloe vera could have enhanced GSH status in cells and thereby afforded protection to hepatic cells from toxic damages.

The effects of silymarin, a proven hepatoprotective agent, are mainly attributable to its antioxidant and free radical scavenging properties<sup>31</sup> (Muriel et al., 1990). Like silymarin, Aloe vera might also act as antioxidant and free radical scavenger.

Some still unexplained mechanisms of Aloe vera may be assumed to be involved in protecting liver from carbon tetrachloride induced toxicity. The hepatoprotective activity of Aloe vera aqueous extract was comparable in the dose of 2 ml/100g/day

# ISSN: 2277-8713 IJPRBS

for 30 days to that with Liv.52 syrup (2 ml/kg) for 10 days. This fact does not undermine the efficacy of the Aloe vera aqueous extract because; the Liv.52 is a hydroalcoholic extract. Thereby, а hydroalcoholic extract of Aloe vera can be expected to deliver these results at much smaller doses and for less duration. Further the pharmacokinetic studies of Aloe vera largely unknown. An elaborate are investigation explore the to pharmacokinetic profile may lead to better efficacy and potency of Aloe vera at smaller doses.

# CONCLUSION

It can be concluded from the study, that Aloe vera aqueous extract is a potent hepatoprotective agent. Also, since the safety profile of Aloe vera aqueous extract has been very encouraging in this study, direct human studies can be undertaken without any risk. Further studies of extract of Aloe vera could be extended for the isolation and structure determination of the hepatoprotective principle(s). Figure 1

Effect of Liv.52 (2 ml/kg, po) and Aloe Vera (AV) in dose of 2 ml/100g/day (po) for different durations, on carbon tetrachloride (CCl4) induced changes in Serum Alanine Transaminase (ALT) (Mean ± SD) (n=6).

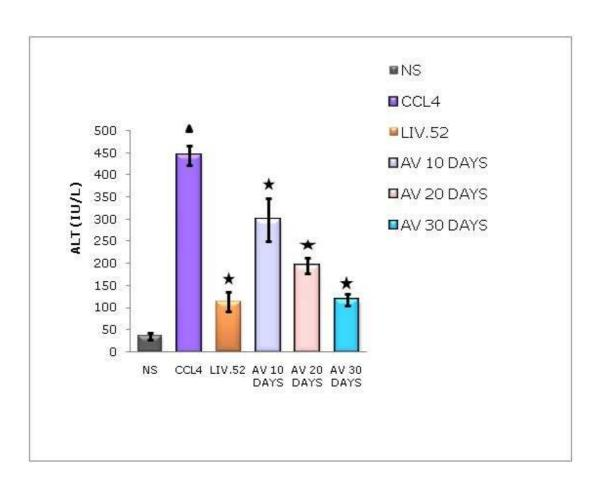

- ▲ p<0.001 as compared to NS treated group.
- **\*** p<0.01 as compared to CCl4 treated group

**NS: Normal Saline** 

Figure 2

Effect of Liv.52 (2 ml/kg, po) and Aloe Vera in dose of 2 ml/100g/day (po) for different durations, on carbon tetrachloride (CCl4) induced changes in Serum Alkaline Phosphatase (Mean  $\pm$  SD) (n=6).

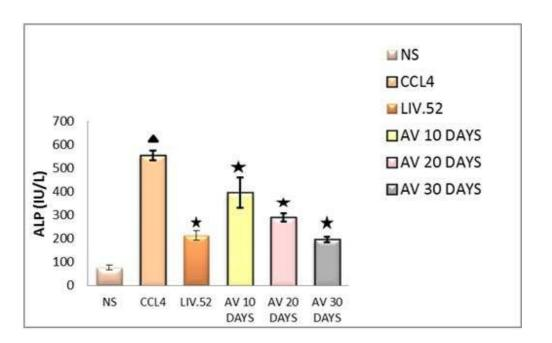

- ▲ p<0.001 as compared to NS treated group
- **\*** p<0.001 as compared to CCl4 treated group.
  - **NS: Normal Saline**

Figure 3

Effect of Liv.52 (2 ml/kg, po) and Aloe Vera (AV) in dose of 2 ml/100g/day (po) for different durations, on carbon tetrachloride (CCl4) induced changes in Serum Total Bilirubin (Mean ± SD) (n=6).

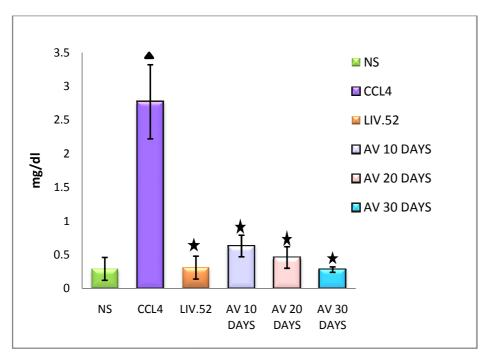

- ▲ p<0.001 as compared to NS treated group.
- ★ p<0.01 as compared to CCl4 treated group
  - **NS: Normal Saline**

Research Article Ravi Kant, IJPRBS, 2013; Volume 2(1): 324-341

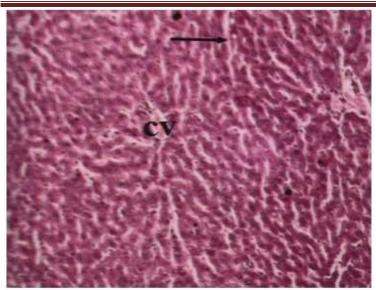

Figure 4 Microscopic features of the liver of Normal Saline treated group (Gr I). Normal hepatic lobule architecture is seen. Hepatocytes and their nuclei are well visible. (H & E stain x400)

CV: Central Vein. Arrow: Sinusoid.

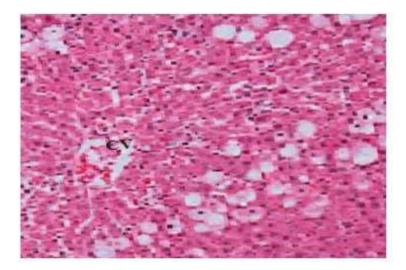

Figure 5 Microscopic features of the liver of CCl4 treated group (Gr II). Extensive centrizonal necrosis is seen. Only cellular debris is seen and no hepatocytes with nuclei are discernible. (H & E stain x400) CV: Central Vein.

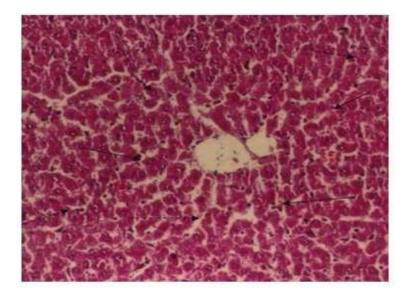

Figure 6 Microscopic features of the liver of Liv.52 treated group (Gr III). Mild hepatocyte swelling is present as indicated by constricted sinusoids. Inflammatory cells are seen mostly around central veins. Necrosis is absent (H & E stain x400). Solid arrows: Sinusoids, Outline arrows: Inflammatory cells

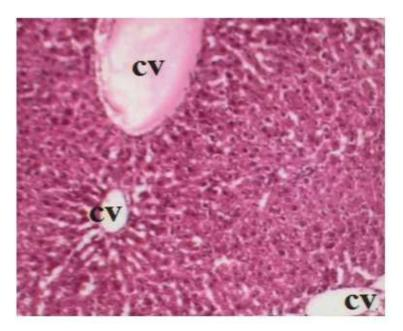

Figure 7 Microscopic features of the liver of group treated with Aloe vera aqueous extract 2ml/100g/d for 10 days (Gr IV). Remarkable feathery degeneration of hepatocytes is seen around the central vein. Further away from the central vein, cells with fatty changes are seen. Necrosis is not seen. (H & E stain x400) CV: Central Vein.

Research Article Ravi Kant, IJPRBS, 2013; Volume 2(1): 324-341

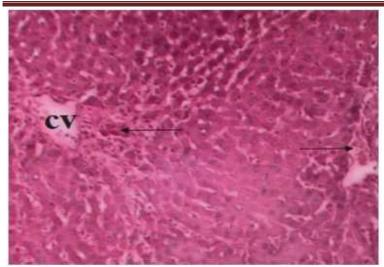

Figure 8 Microscopic features of the liver of group treated with Aloe vera aqueous extract 2ml/100g/d for 20 days (Gr V). Centrizonal area is conspicuous by the presence of hepatocytes showing fatty changes. Necrosis is not seen (H & E stain x400). CV: Central Vein. Arrows: showing feathery degeneration.

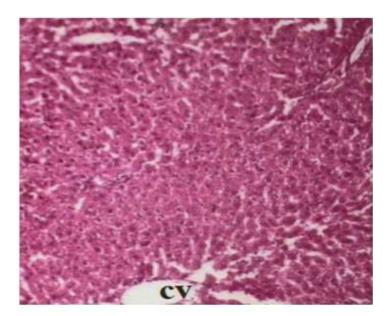

Figure 9 Microscopic features of the liver of group treated with Aloe vera aqueous extract 2ml/100g/d for 30 days (Gr VI). Constricted sinusoids (solid arrows) are seen pointing to mild hepatocyte swelling. Necrosis is absent. (H & E stain x400) CV: Central vein

# Table-1

# Effect of Liv.52 (2 ml/kg) and Aloe Vera (AV) in dose of 2 ml/100g/day for different durations, on carbon tetrachloride (CCl4) induced changes in various biochemical parameters (Mean ± SD) (n=6).

TREATMENT	ALANINE	ALKALINE	TOTAL
	TRANSAMINASE (IU/I)	PHOSPHATASE	BILIRUBIN
		(IU/I)	(mg/dl)
Normal Saline	35.41±7.05	76.74±10.76	0.29±0.17
CarbonTetrachloride (1ml/kg,ip)	444.38±48.69**	554.22±64.92**	2.77±0.55**
Liv.52 (2ml/kg),for 10 days + CCl4 on 10 <sup>th</sup> day	114.43±21.99*	212.09±20.42*	0.31±0.17*
AV 2 ml/100g/d,for 10 days +CCl4 on 10 <sup>th</sup> day	298.48±27.56*	394.76±17.93*	0.63±0.16*
AV 2 ml/100g/d,for 20 days + CCl4 on 20 <sup>th</sup> day	194.92±13.38*	290.22±20.06*	0.45±0.16*
AV 2 ml/100g/d,for 30 days + CCl4 on 30 <sup>th</sup> day	117.63±12.67*	195.34±17.87*	0.27±0.05*

\*\*p<0.001 as compared to normal saline treated group.

\*p<0.001 as compared to CCl4 treated group.

# REFRENCES

- Karan M, Vasisht K, Handa SS.
   Antihepatotoxic activity of Swertia chirataon carbon tetrachlorideinducedhepatotoxicity in rats.
   Phytotherapy Research 1999; 13: 24–30.
- 2. Chaterrjee TK. Medicinal Plants with Hepatoprotective Properties. Herbal Options. Books and Applied Allied (P) Ltd., Calcutta 2000; 143.
- 3. <u>http://www.himalayahealthcare.com/res</u> <u>earchpaper/liv52.htm</u>

4. http://www.karinya.com/liver.htm

5. Wixson SK, White WJ. A comparison of Pentobarbital, Fentanyl-Droperdiol, Ketamine-Xylazine and Ketamine-Diazepam Anesthesia in Adult Male Rats. LAS 1987; 37: 726-730.

6. Reitman S, Frankel S, Am J. Clin Pathol 1957; 28: 56-63.

 Kind PRN, King EJ. Estimation of plasma phosphatase by determination of hydrolysed phenol with amino-antipyrine.
 Journal of clinical Pathology 1954;7: 322.

 8. Tietz NW. Fundamentals of Clinical Chemistry. WB Saunders Company 1986; 1388-1390.

9. Ghosh MN. Fundamentals of experimental pharmacology. 4<sup>th</sup> ed. Kolkata: Hilton & Company 2008; 235-237, 273.

 Talib VH. A handbook of medical laboratory technology. 2<sup>nd</sup> ed. New Delhi: CBS Publishers & Distributors 2007; 155-167.

 Clayden EC. Practical Section Cutting and Staining - Part 1, London: Churchill Livingstone 1971; 69. 12. Slater TF. Biochemical mechanism of liver injury. London Academic Press 1965.

 Recknagel RO, Glende RA, Hruszkewycz AM. In: Pryor, E. A. Jr. (Ed.), Free Radicals in Biology, Vol. II. Academic Press NY 1976; 97-132.

14. Recknagel RO. A new direction in the study of carbon tetrachloride hepatotoxicity. Life Science 1983; 33: 401-408.

15. DeGroot H, Noll T. The crucial role of low steady state oxygen partial pressures in haloalkan free-radical mediated lipid peroxidation. Biochemical Pharmacology 1986; 35: 15-19

16. Recknagel RO, Glende EA. Carbon tetrachloride hepatotoxicity: an example of lethal cleavage. Critical Review Toxicology 1973; 2: 263-297.

17. Gravel E, Albano E, Dianzani MU, Poli G,
Slater TF. Effects of carbon tetrachloride on
isolated rat hepatocytes: Inhibition of
protein and lipoprotein secretion".
Biochemical Journal 1979; 178: 509-512.

18. Wolf CR, Harrelson WG, Nastainczyk WM, Philpot RM, Kalyanaraman B, Mason

monooxygenase systems and its relationship to lipid peroxidation. Molecular Pharmacology 1980; 18: 553-558.

 Azri S, Mat, HP, Reid LL, Gandlofi AJ, Brendel K. Further examination of the selective toxicity of CCl4 rat liver silices. Toxicology and Aplied Pharmacology 1992; 112: 81-86.

20. Visweswaram B, Rao PR, Satyanarayan S.
A non invasive method for screening hepatoprotective drugs against carbon tetrachloride induced hepatotoxicity".
Indian Journal of Pharmacology 1994;
26:301-303

21. Jayasekhar P, Mohanan PV, Rathinam K. Hepatoprotective activity of ethyl acetate extract of Acacia catechu. Indian Journal of Pharmacol 1997; 29: 426-428.

22. Kulcsar GJ, Kulcsar A. Studies on the effect of ursodesoxycholic acid on rats with acute carbonte trachloride injury. Arzneimittel-Forschung 1997; 47: 659-661.

23. Gumucio JJ. Hepatocyte heterogeneity:The coming of age from the description of a biological curiosity to a partial

understanding of its physiological meaning and regulation. Hepatology 1989; 9: 154.

24. Weber LWD, Boll M, Stampfl A. Hepatotoxicity and mechanism of action of haloalkanes: Carbon tetrachloride as a toxicological model. Critical reviews in toxicology 2003; 33: 105-136.

- 25. Wroblewski F, La Due JS. Serum glutamic oxaloacetic transaminase activity as an index of liver cell injury from cancer. A preliminary report Cancer 1955;8:1155-1163.
- 26. Molander DW, Sheppard E, Payne MA.Serum transaminase in liver disease. J. Am.Med. Assoc 1957; 163: 1461-1465.

27. Zelman S, Wang CC, Appelhanz I.
Transaminases in needle aspiration biopsies. Am. J. Med. Sci 1959; 237: 323-333.

28. Boudreau MD, Beland FA. An evaluation of the biological and toxicological properties of Aloe barbadensis (miller), Aloe vera. Journal of environmental science and health. Part C, Environmental carcinogenesis & ecotoxicology reviews 2006; 24: 103–105.

29. King GK, Yates KM, Greenlee PG. The effect of Acemannan Immunostimulant in combination with surgery and radiation therapy on spontaneous canine and feline fibro sarcomas. Journal of the American Animal Hospital Association 1995; 31: 439–447.

30. Eshun K, He Q. Aloe vera: a valuable ingredient for the food, pharmaceutical and

cosmetic industries--a review. Critical reviews in food science and nutrition 2004; 44: 91–96.

31. Muriel P, Mourelle M. Prevention by silymarin of membrane alterations in acuteCCl 4 liver damage. J Appl Toxicol 1990; 10: 275-279